**In the spinal column there are seven cervical vertebrae, twelve thoracic vertebrae, five lumbar,**



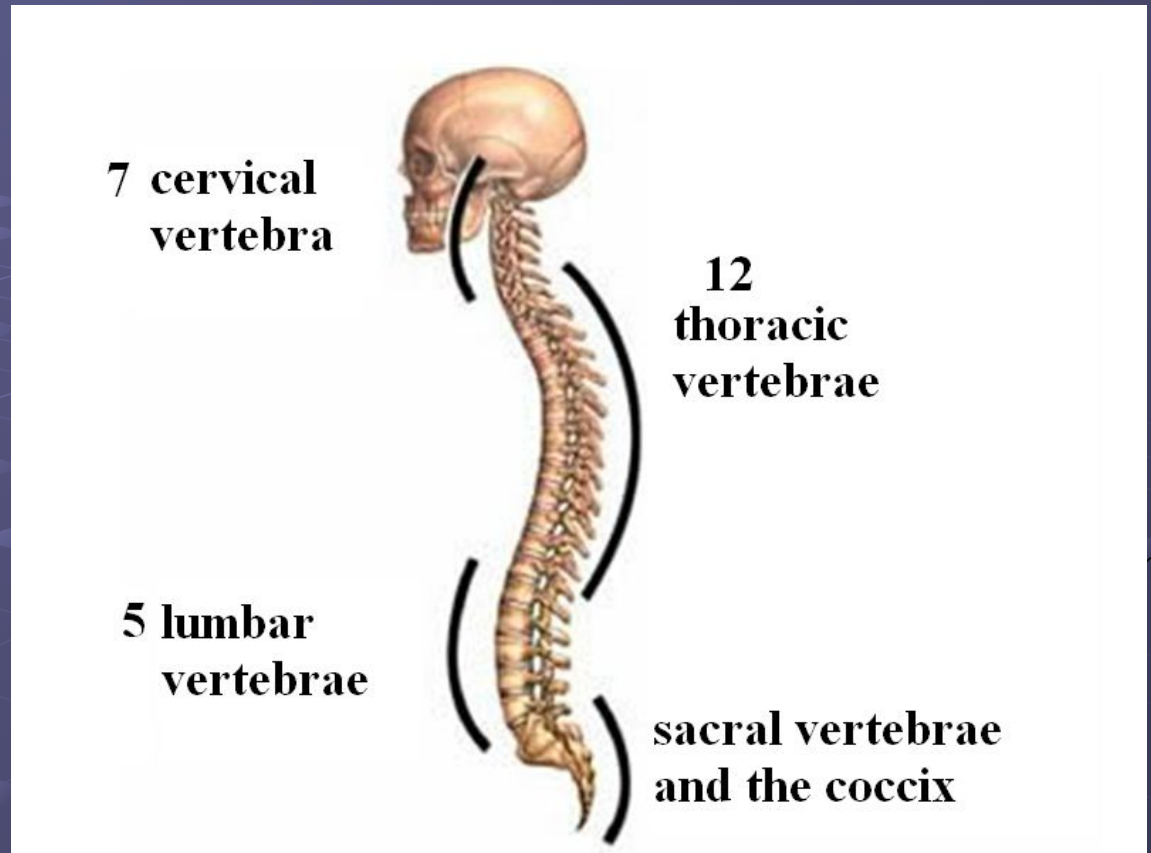

**five sacral vertebrae and from one to five vertebrae which form the coccyx.**